#### NATIONAL UNIVERSITY HOMECOMING 2022

**CLINICAL CASE STUDIES** 

## • 14 YEAR OLD MALE BASKETBALL PLAYER WITH EXERCISE INDUCED BACK PAIN





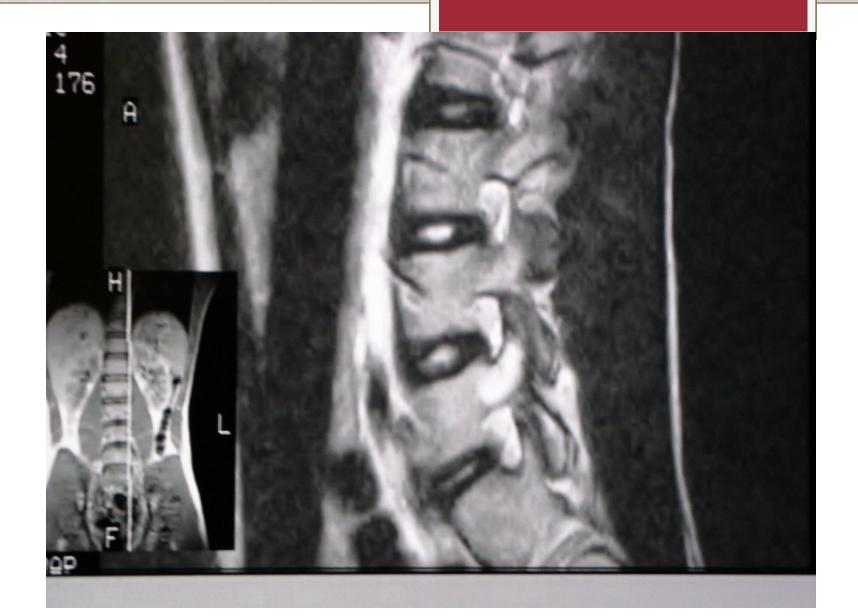

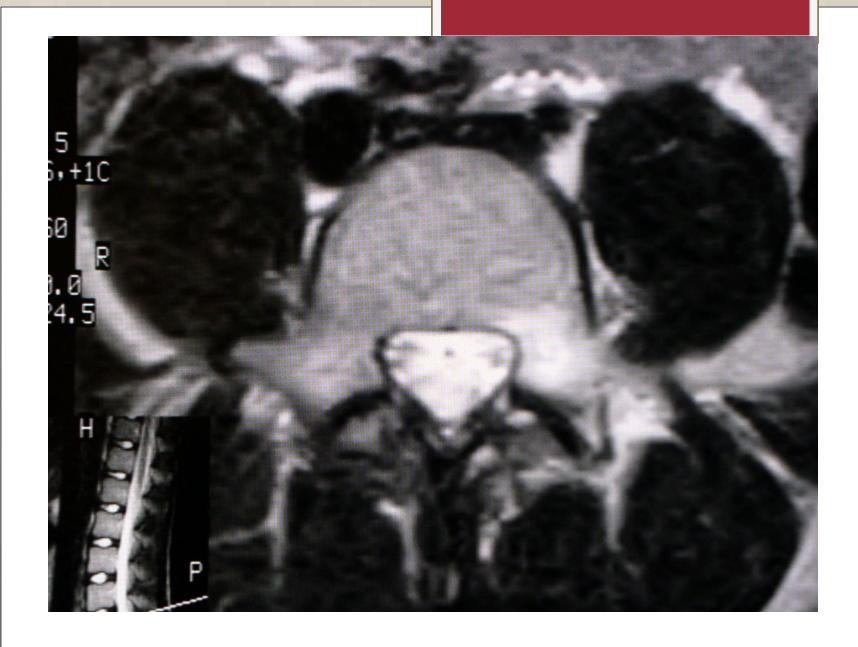

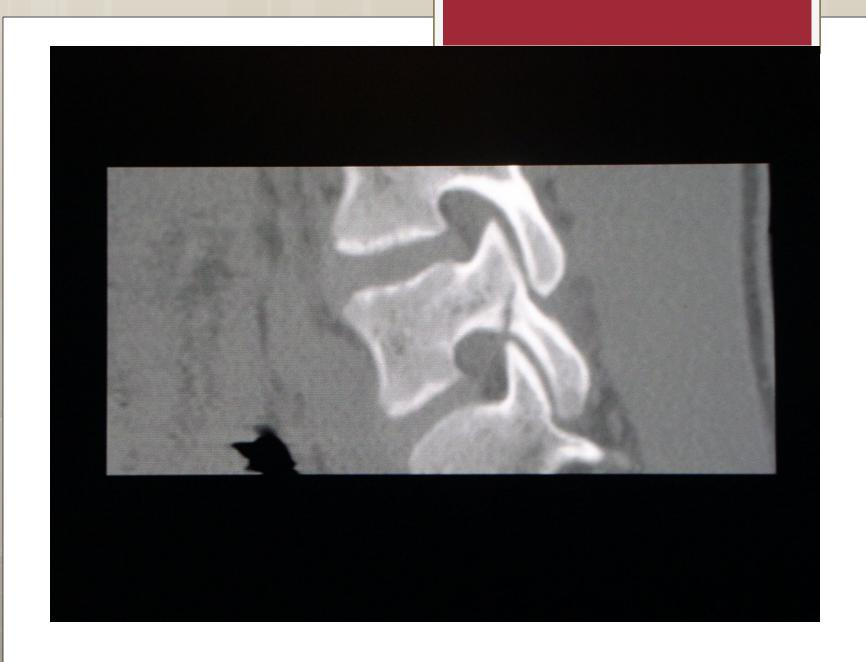

# •55 YEAR OLD FEMALE WITH INSIDIOUS ONSET LOW BACK PAIN









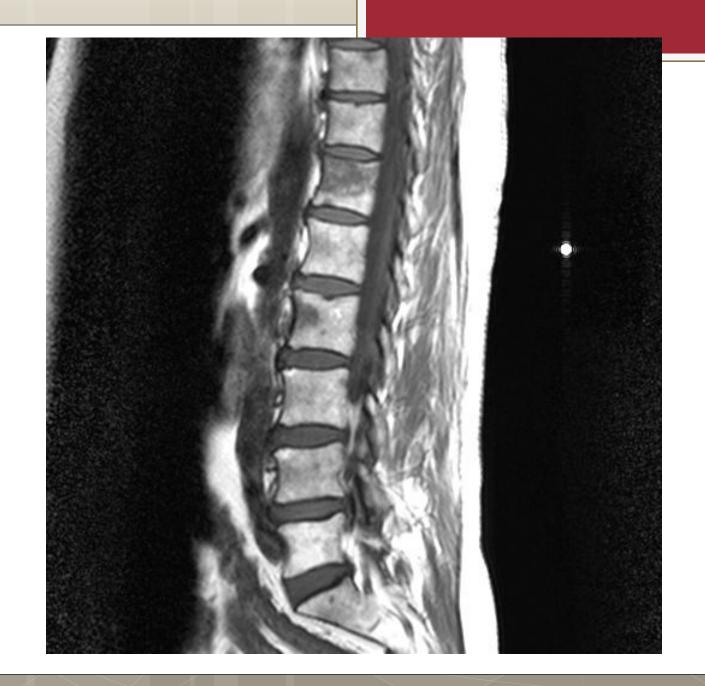

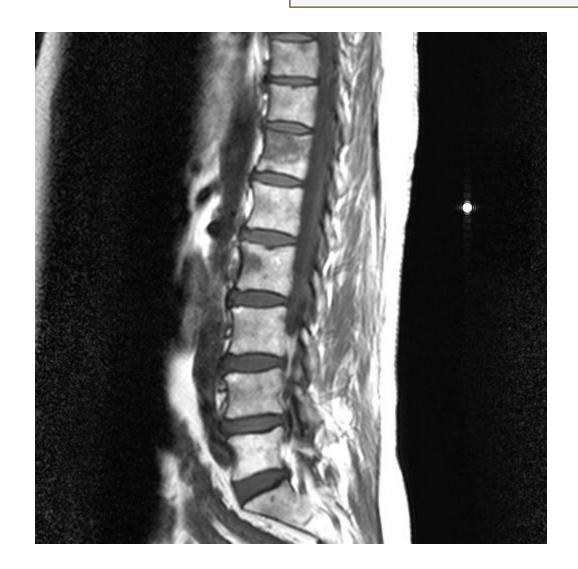

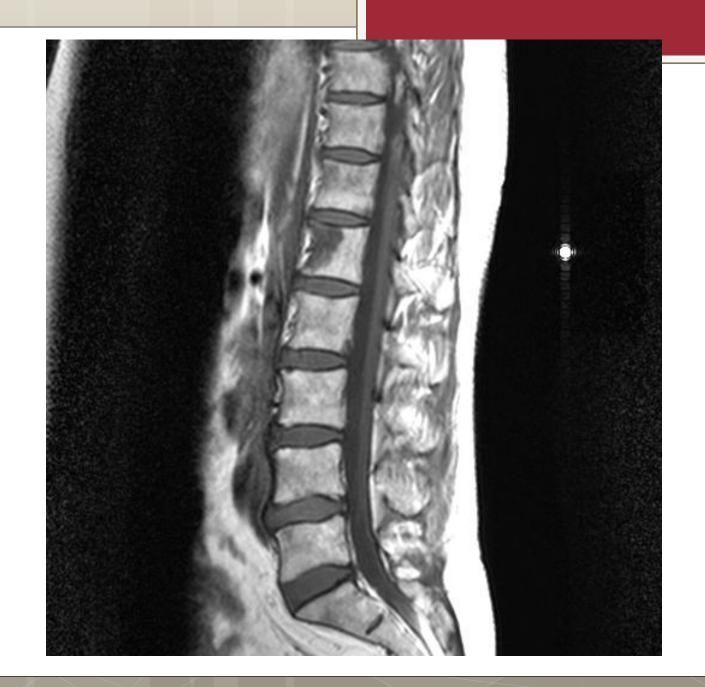

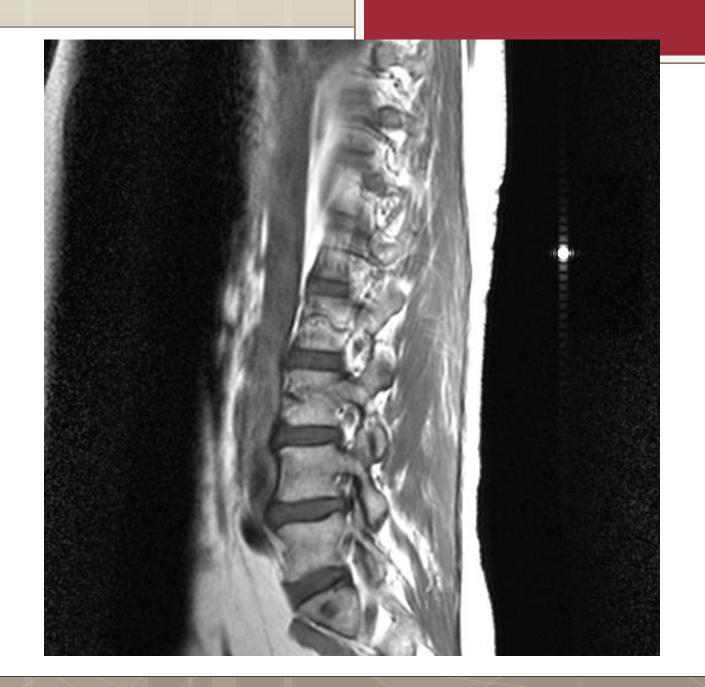

#### •58 YEAR OLD MALE WITH ONGOING BACK PAIN FOR YEARS





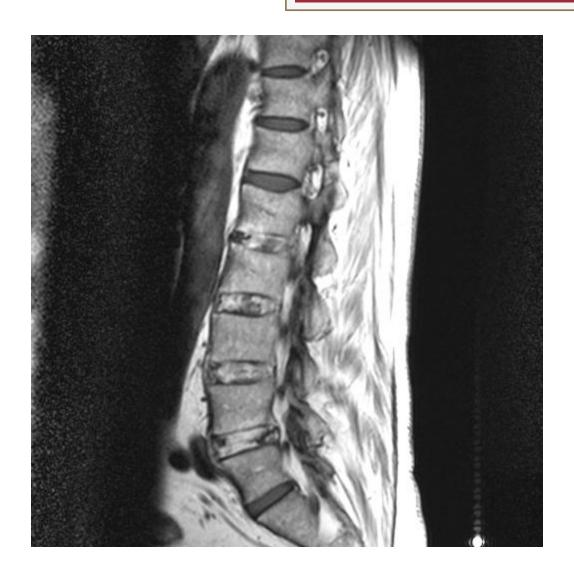

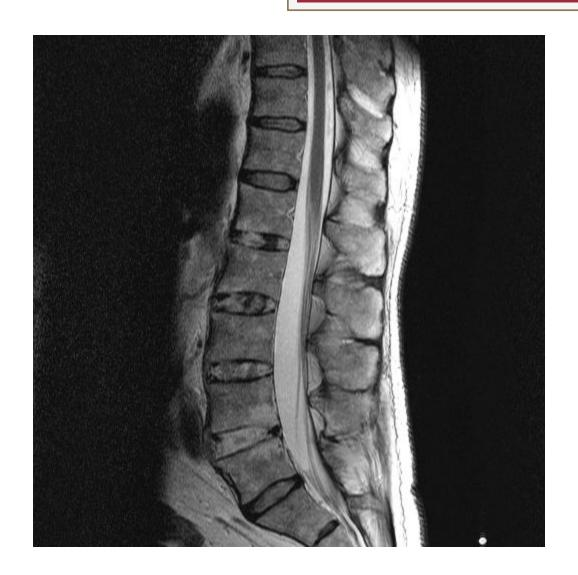

#### •36 YEAR OLD MALE WITH LOW BACK PAIN UNKNOWN ORIGIN

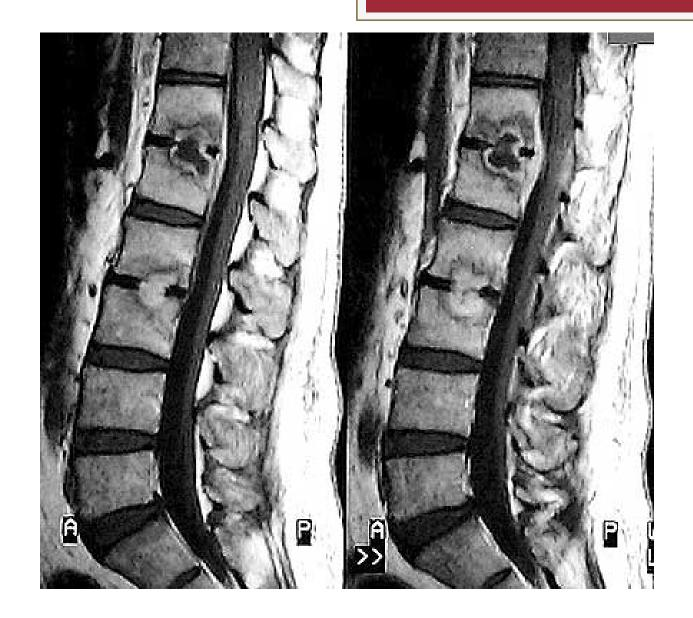

#### • PROTRUSION OR EXTRUSION

OAND MHAS



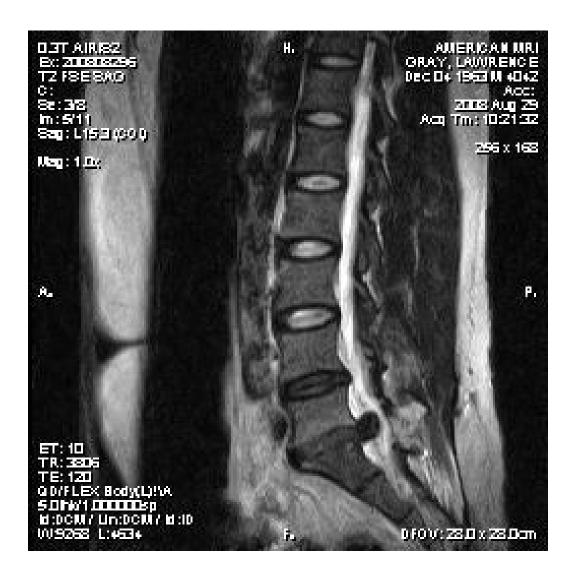

### • 28 YEAR OLD MALE WITH EXTREME LOW BACK PAIN WHICH HAS GOTTEN EXTREMELY WORSE

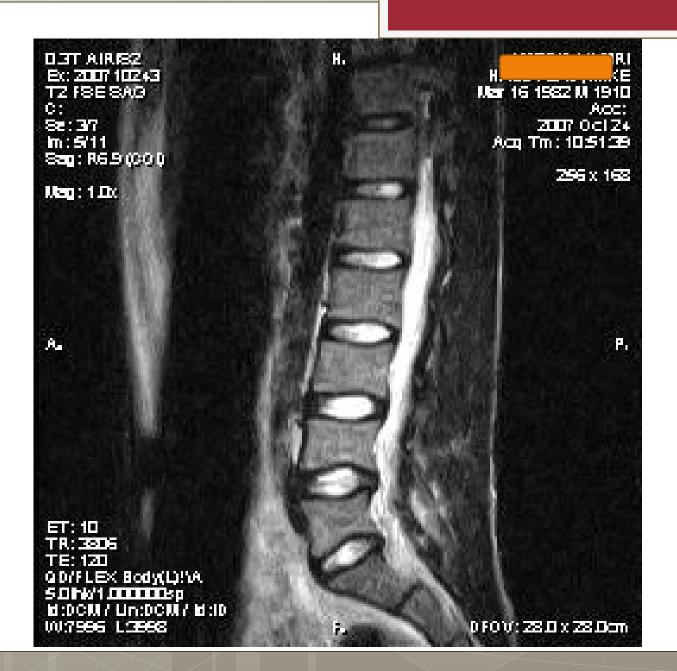

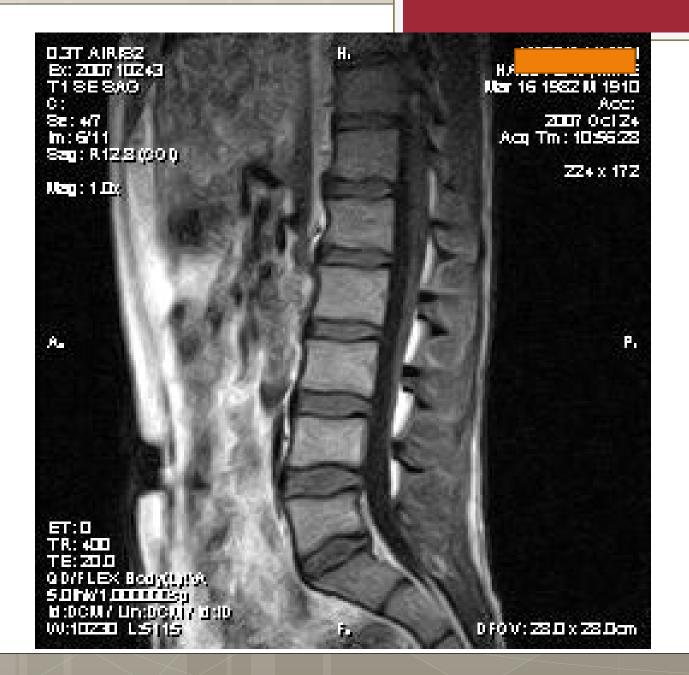

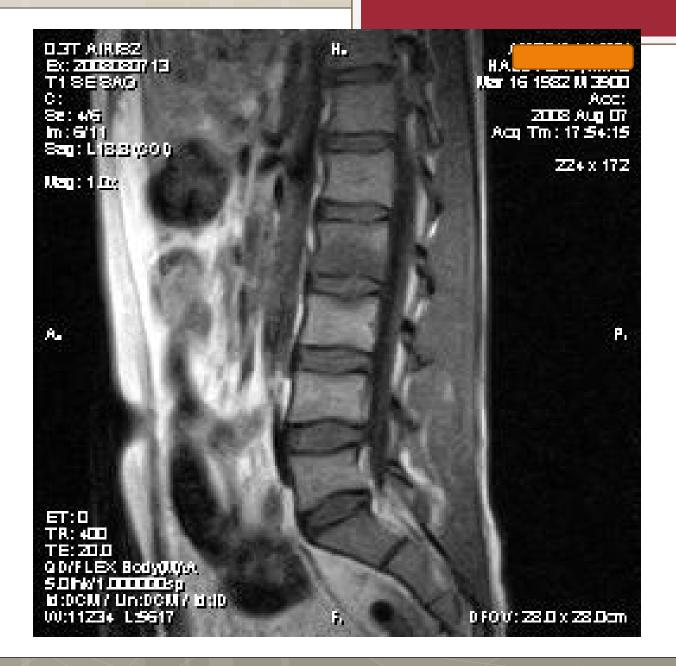

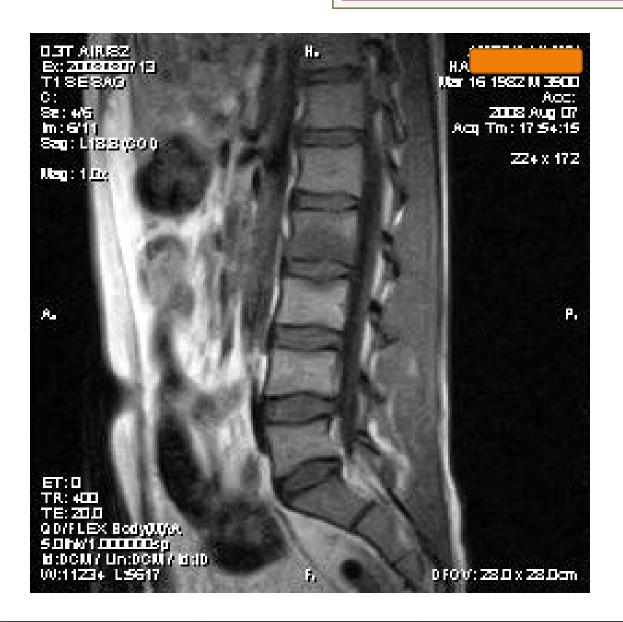

#### •45 YEAR OLD MALE WITH MID BACK PAIN











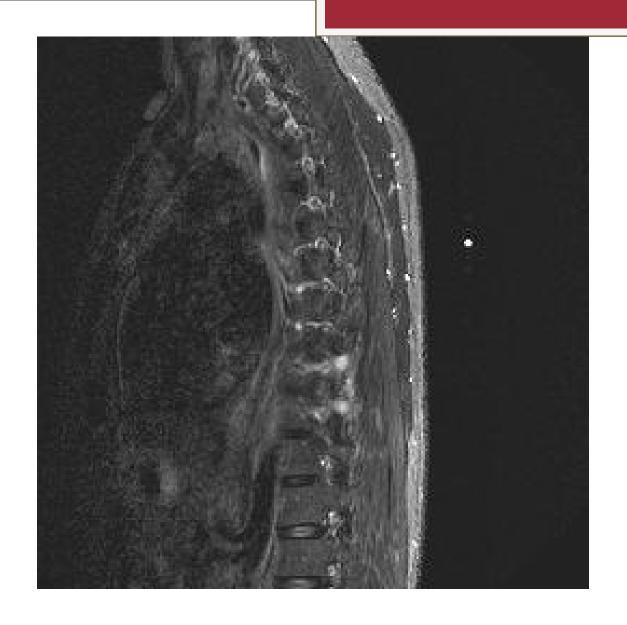

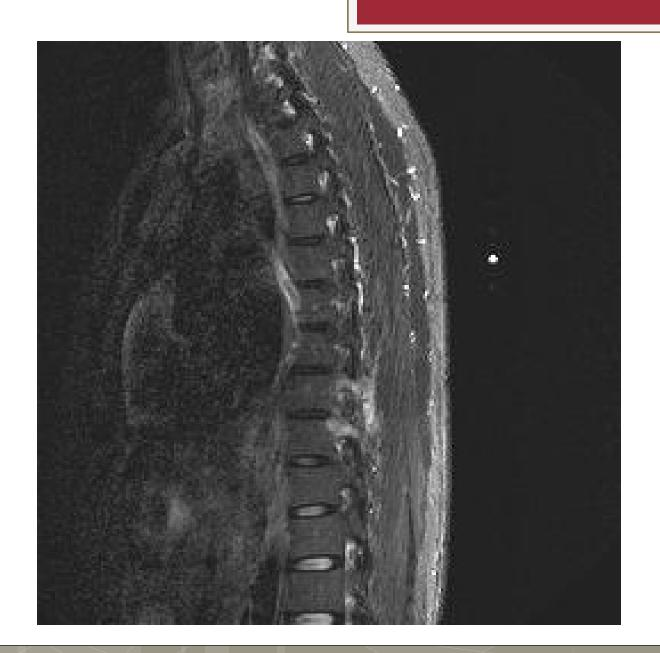

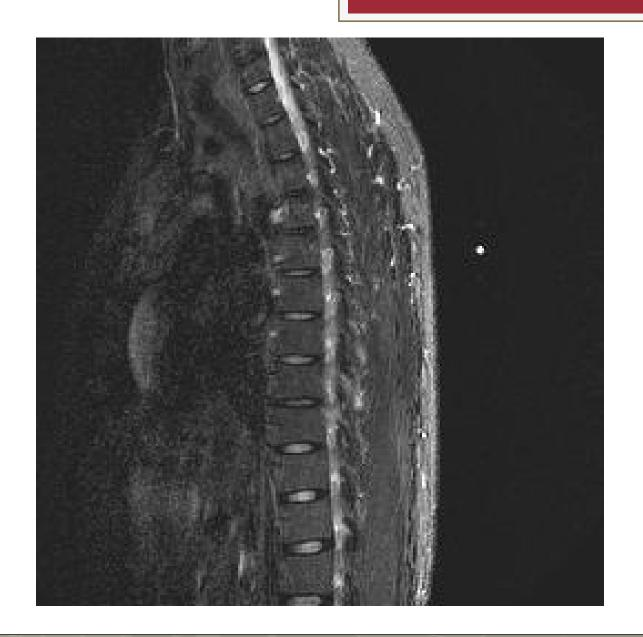

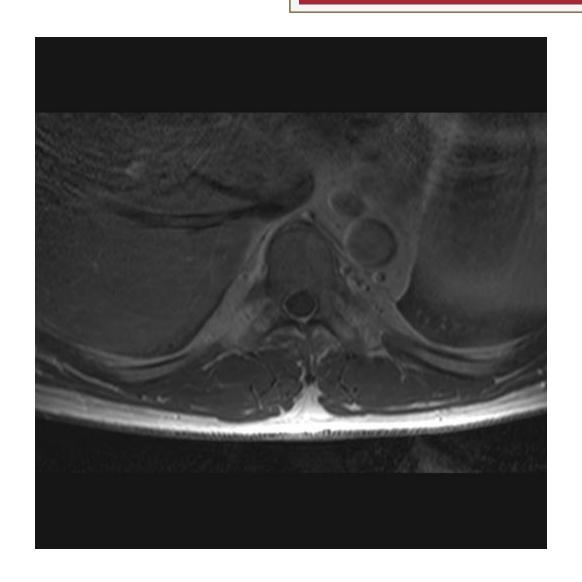

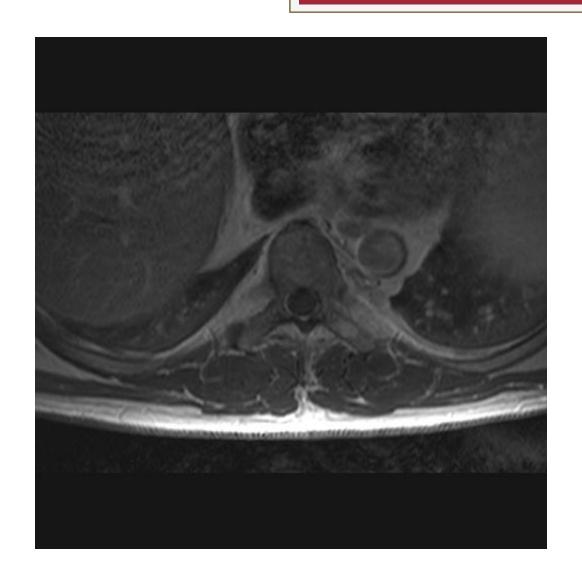

# 25 YEAR OLD WITH LOW BACK PAIN







 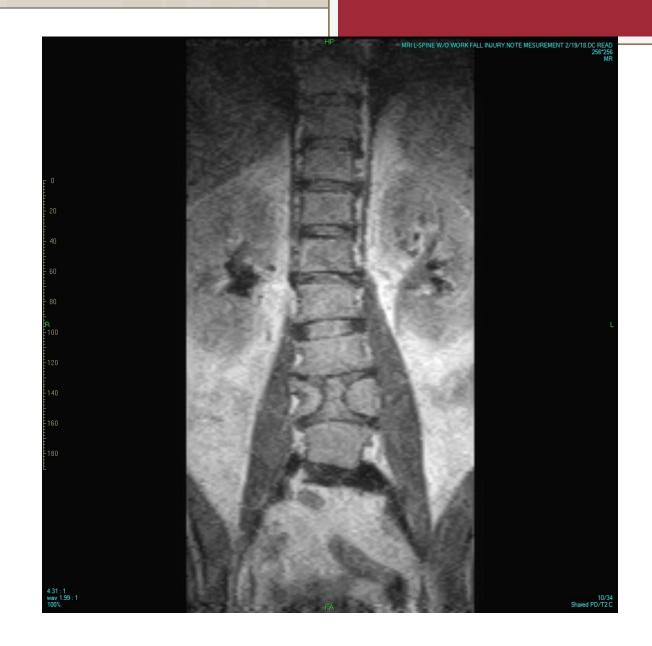 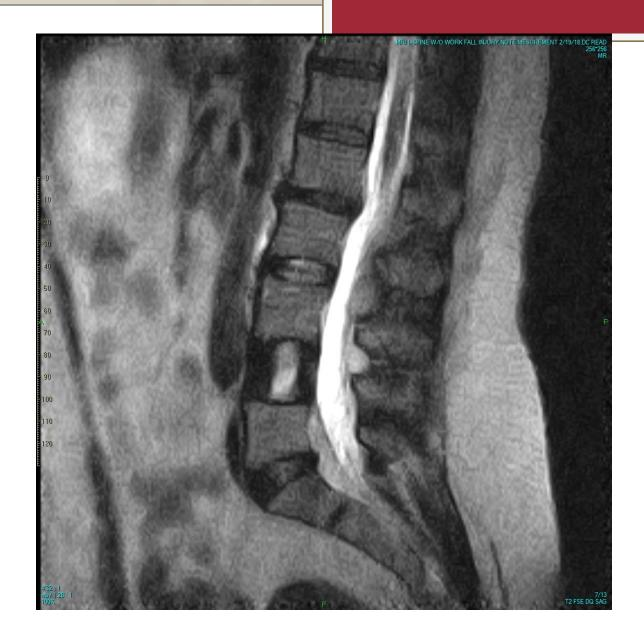 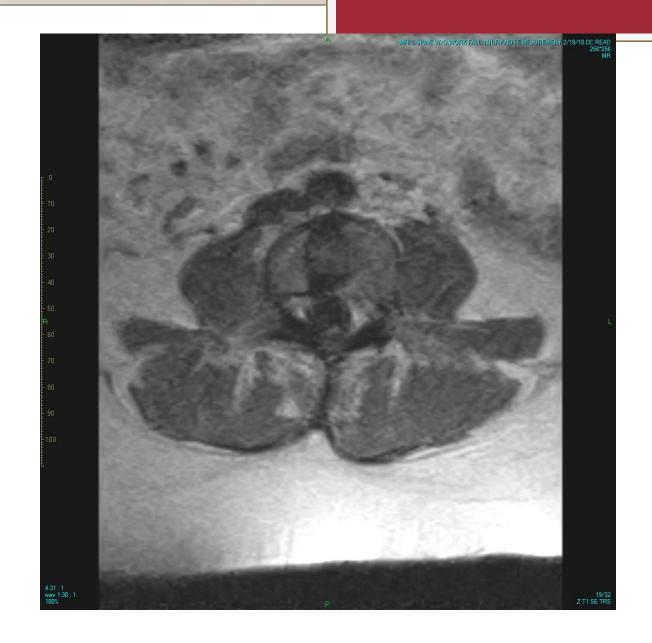 63 YEAR OLD MALE WITH ONGOING LOW BACK PAIN HAS BEEN TREATED FOR 3 WEEKS





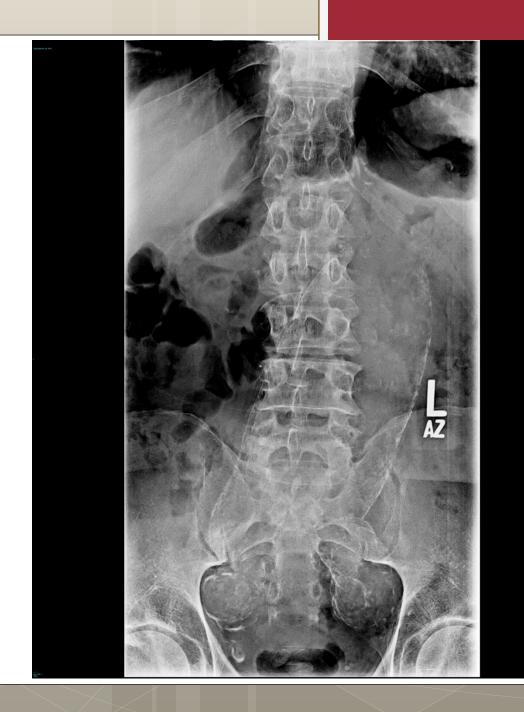

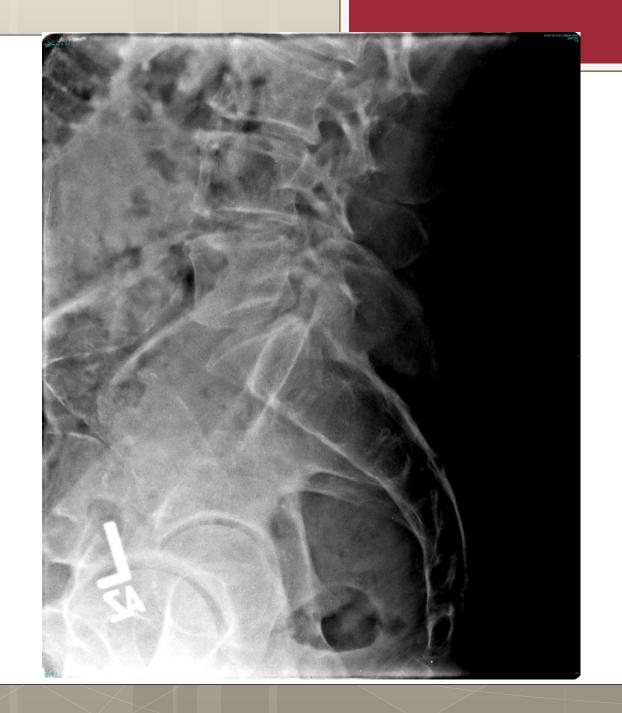

- EXAMINE THE AORTA
- VISUALIZE
- AUSULTATE
- PALPATE
- IN ORDER

# •32 YEAR OLD MALE WITH MID BACK PAIN

ru0 Ex:

T-SPINE LAT

C:

Se: 1007/7 lm: 1007/1 CHEST

Mag: 1.0x

M 00000000

Acc:

2019 Feb 19

Acq Tm: 09:17:04.497

Lin:DCM / Lin:DCM / Id:ID

W:1024 L:512

ERMF:

### •40 YEAR OLD WITH MID BACK PAIN



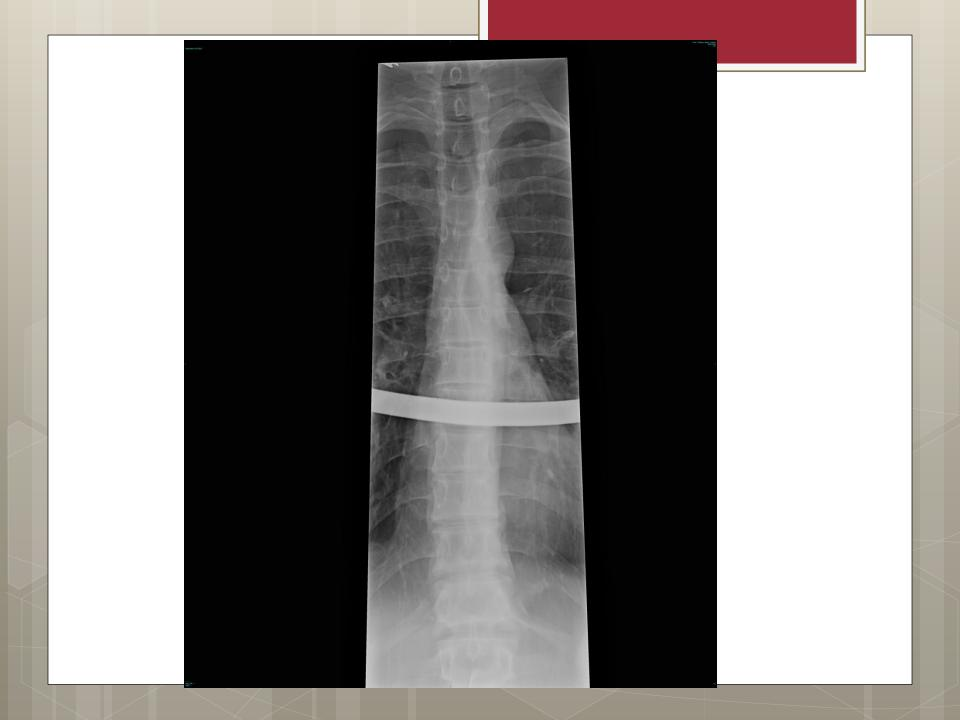

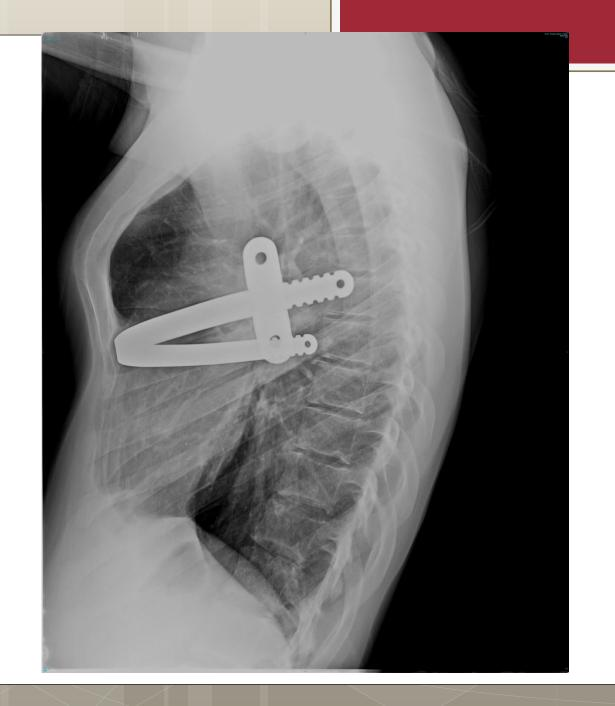

### •54 YEAR OLD WITH RIGHT HIP PAIN





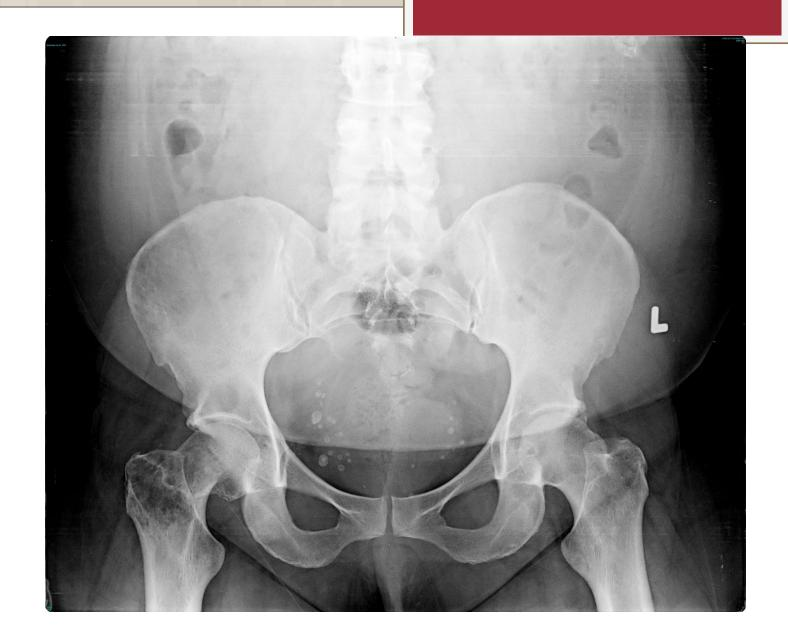

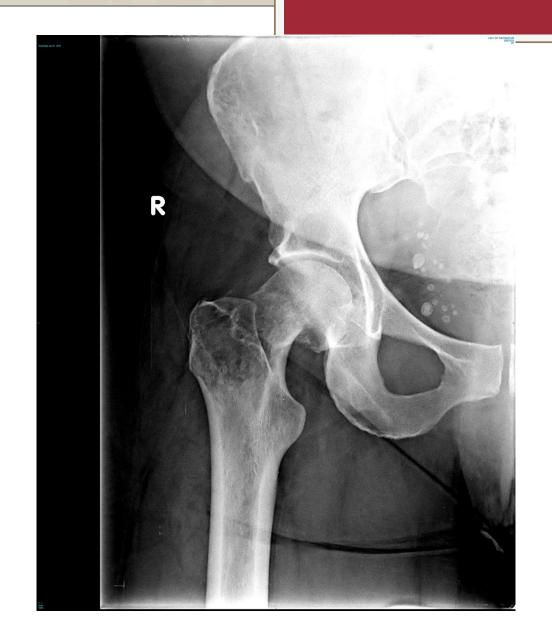

# •37 YEAR OLD WITH RIGHT HIP PAIN



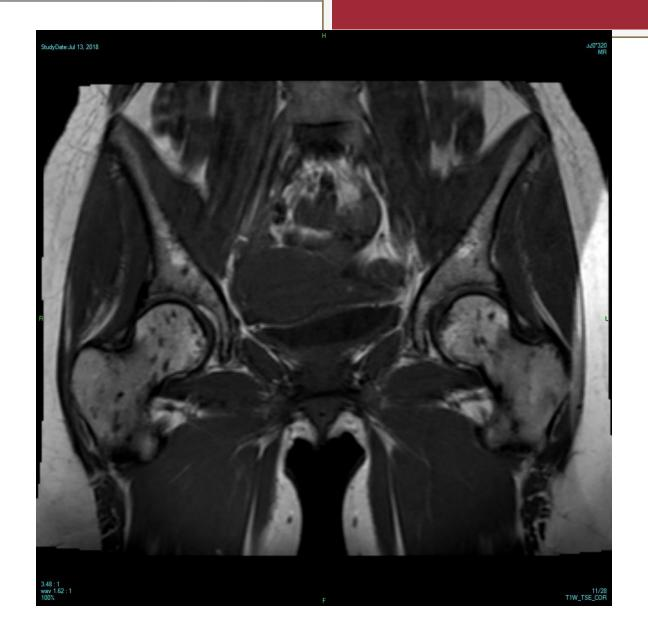

### •33 YEAR OLD LOW BACK PAIN AFTER MVA





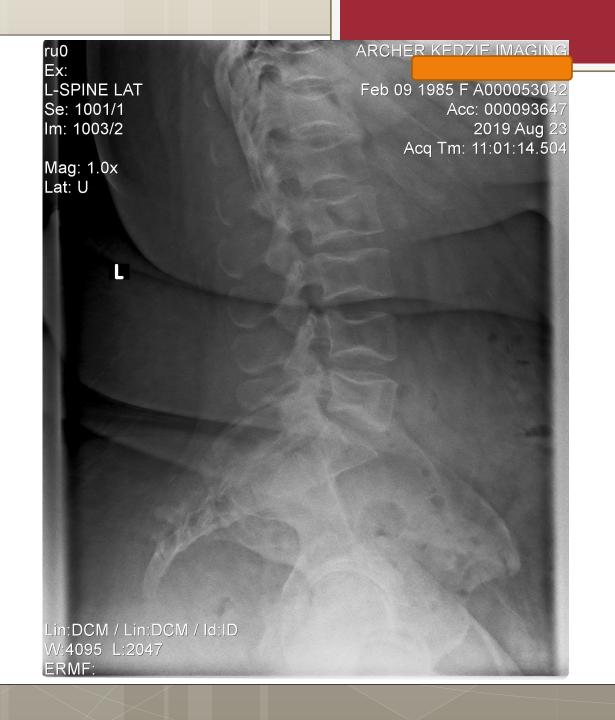

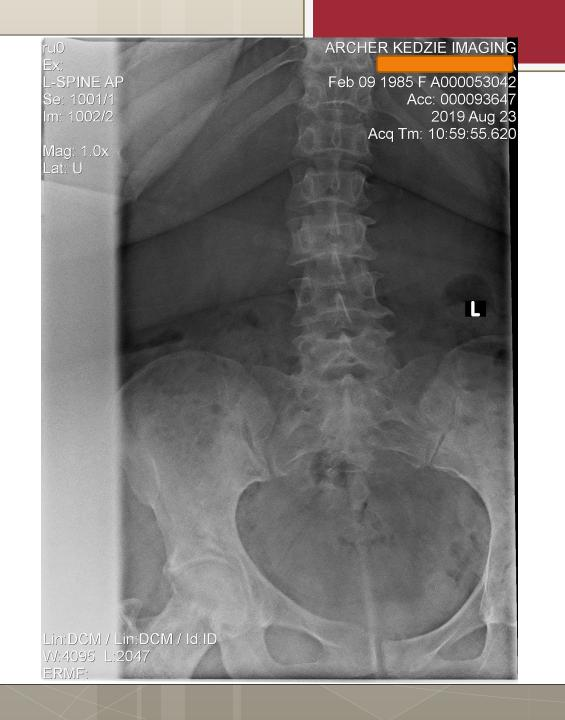

**o**57 YEAR OLD WITH NECK PAIN





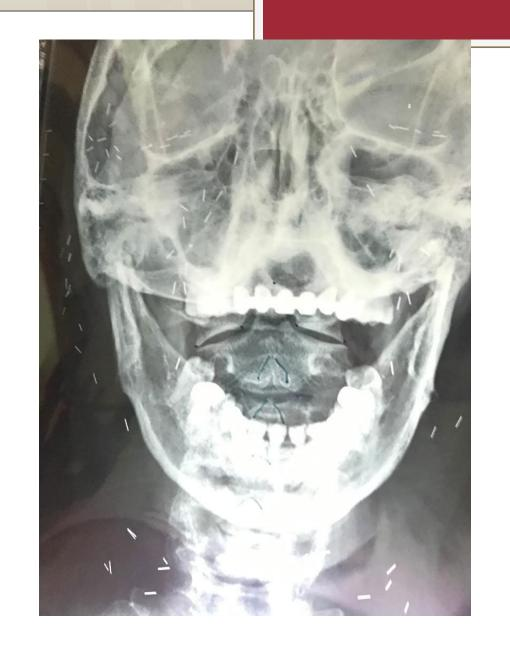

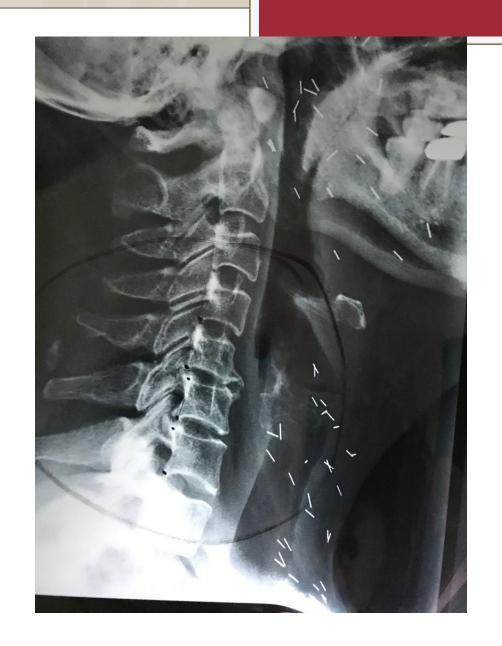

•BERTOLOTTI'S SYNDROME





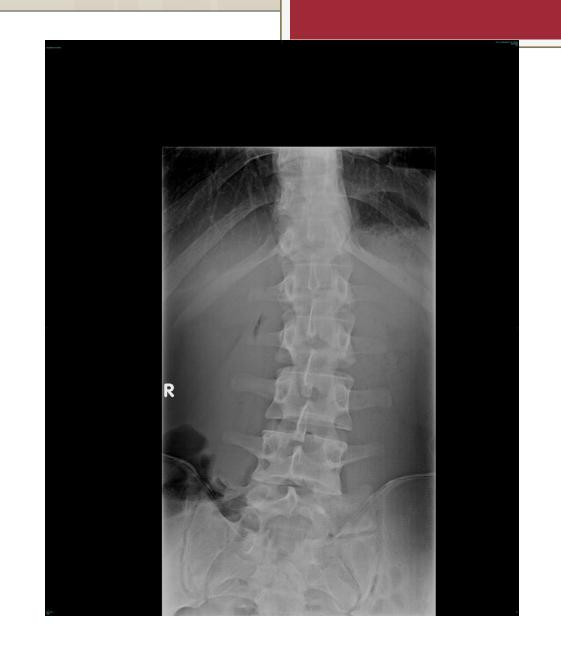

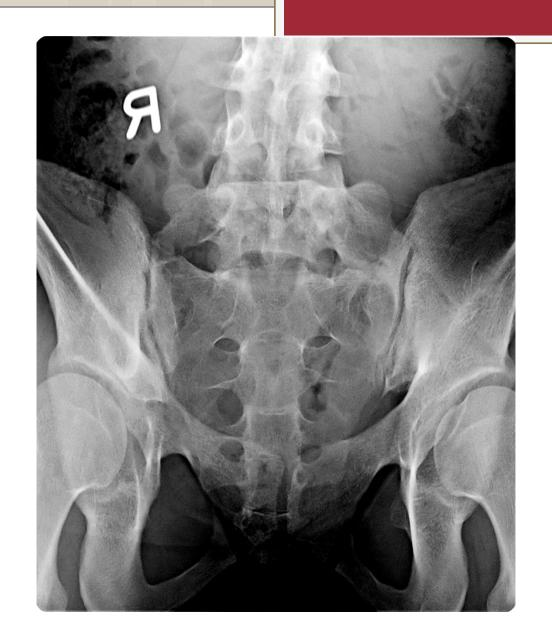

- 58 YEAR OLD FALL OFF OF A LADDER
- WENT TO ER AND WAS RELEASED.
- PRESENTED 5 DAYS LATER TO OFFICE







 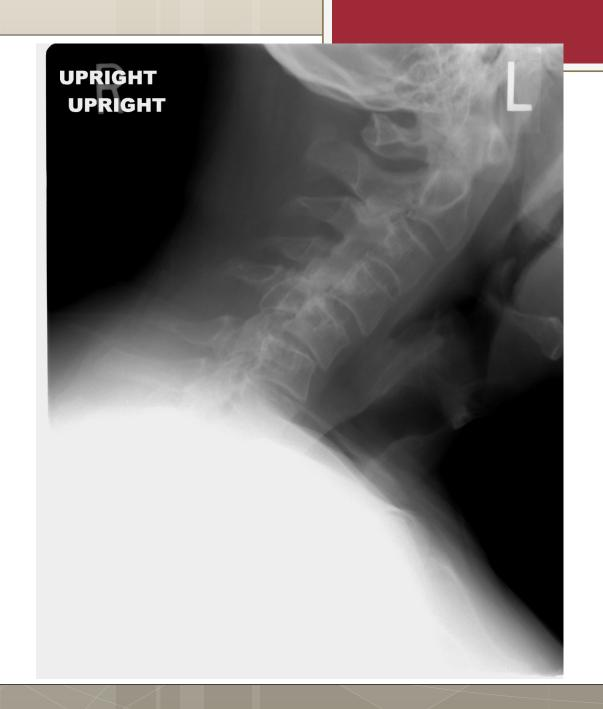 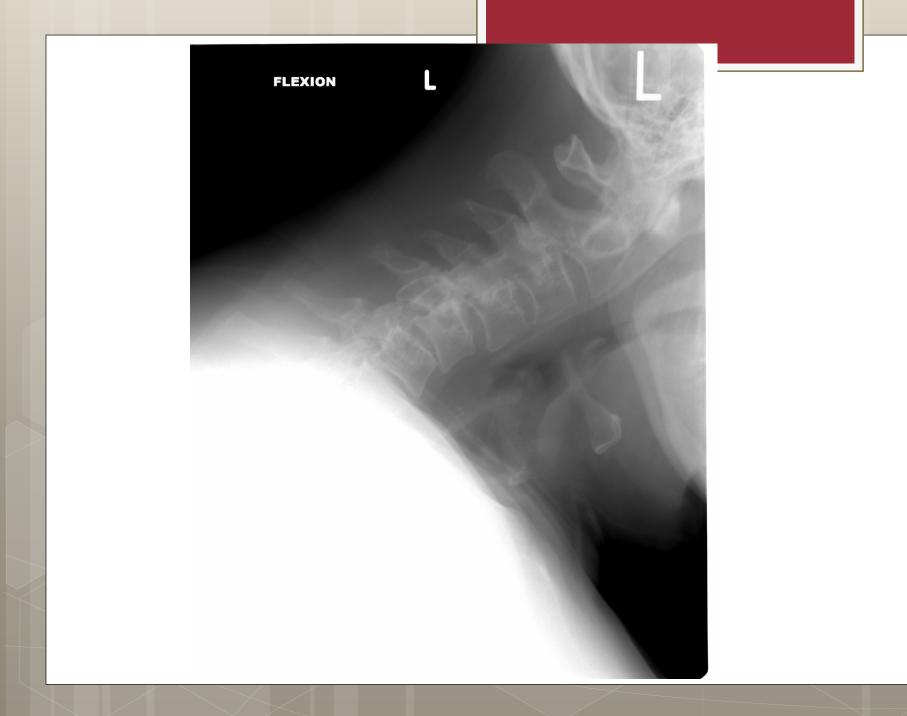 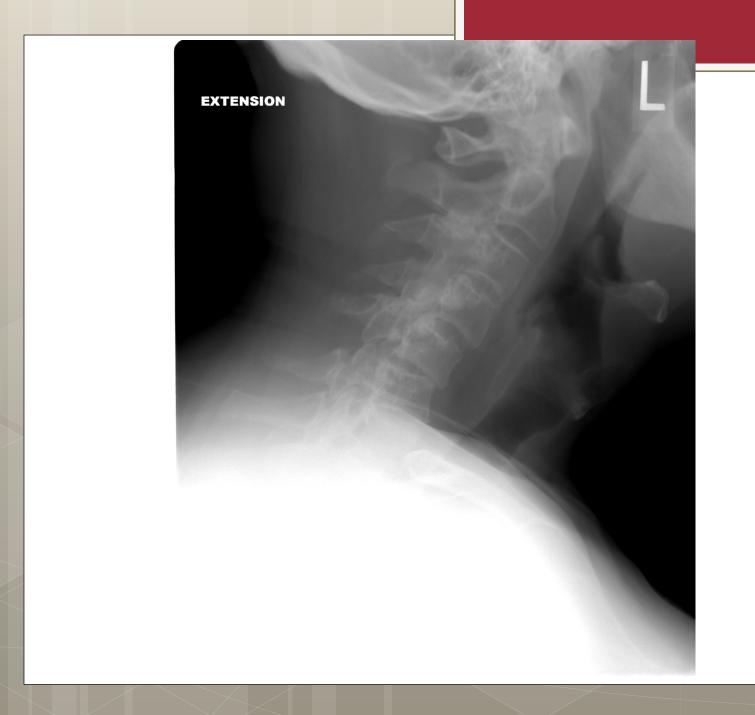 45 YEAR OLD FEMALE WITH LOW BACK AND HIP PAIN



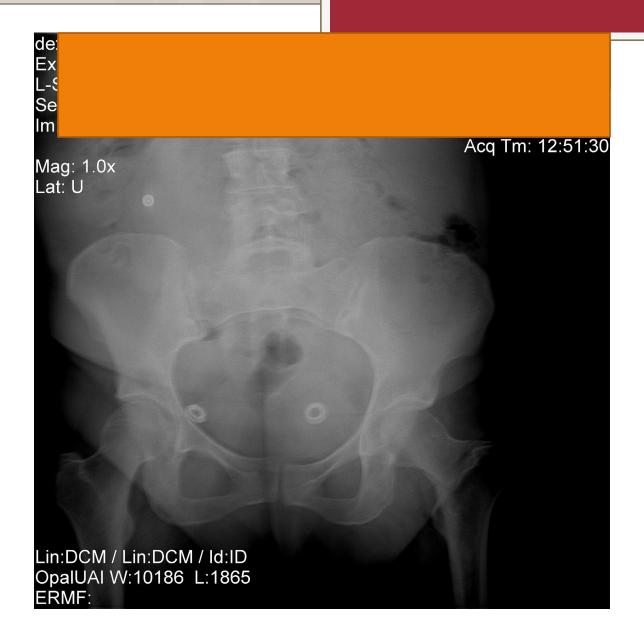

**o**52 YEAR OLD WITH KNEE PAIN





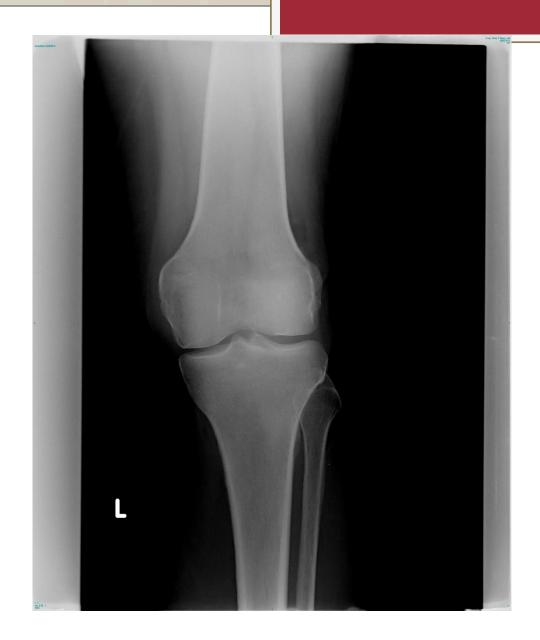

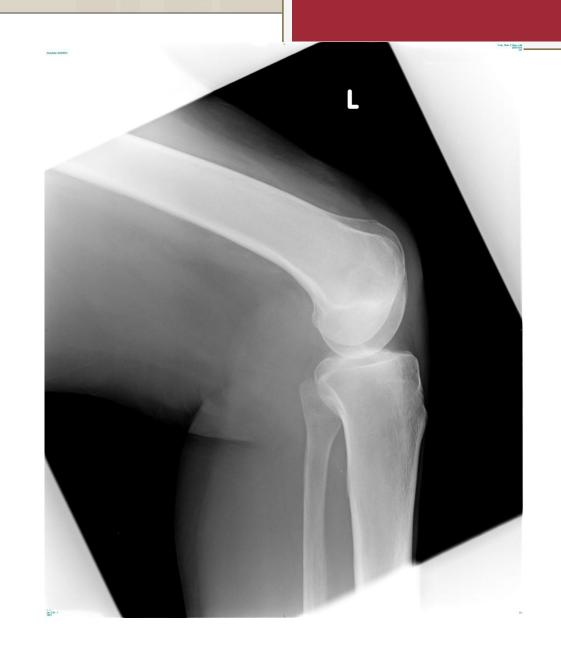

• 32 YEAR OLD MALE MVA WITH NECK PAIN AND RADICULOPATHY





